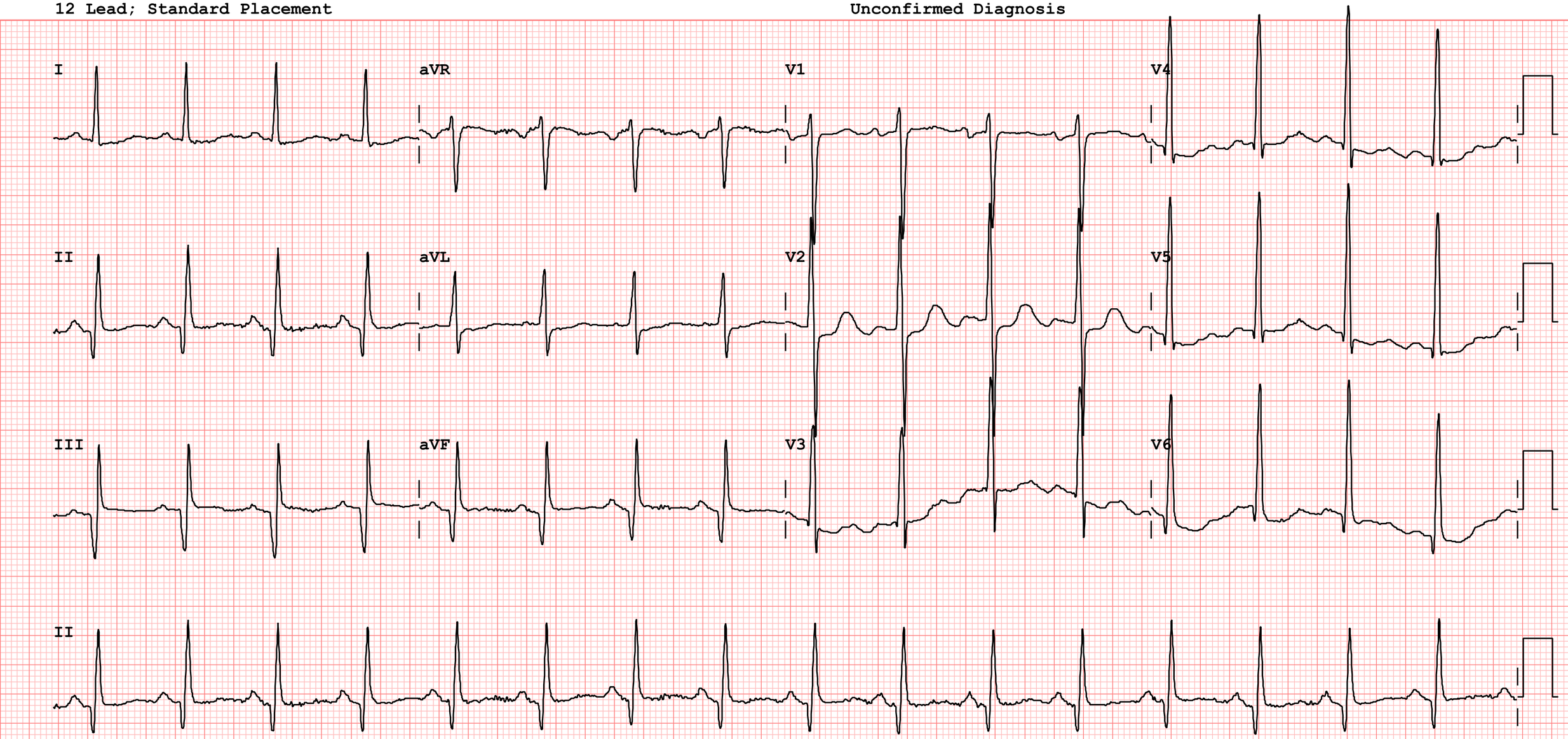
HABEEBUDDIN 24/06/2021 16:24:41

53 Years Male SRINIVASA HEART CENTRE,HNK,WGL.

Rate	98	. SINUS RHYTHM.....normal P axis, V-rate 50- 99
RR	612	. PROBABLE LEFT ATRIAL ENLARGEMENT.....P >50mS, <-0.10mV V1
PR	173	. ABNORMAL R-WAVE PROGRESSION, EARLY TRANSITION.....QRS area>0 in V2
QRSD	95	. LVH WITH SECONDARY REPOLARIZATION ABNORMALITY.....multi-LVH criteria, abnrm ST-T
QT	321	. INFERIOR INFARCT, OLD.....Q >35mS, II III aVF
QTcB	410	
QTcF	378	
--AXIS--		
P	56	
QRS	28	
T	29	

- ABNORMAL ECG -

12 Lead; Standard Placement Unconfirmed Diagnosis



Device: Speed: 25 mm/sec Limb: 10 mm/mV Chest: 10.0 mm/mV F 60~ 0.15-150 Hz 100B CL P?